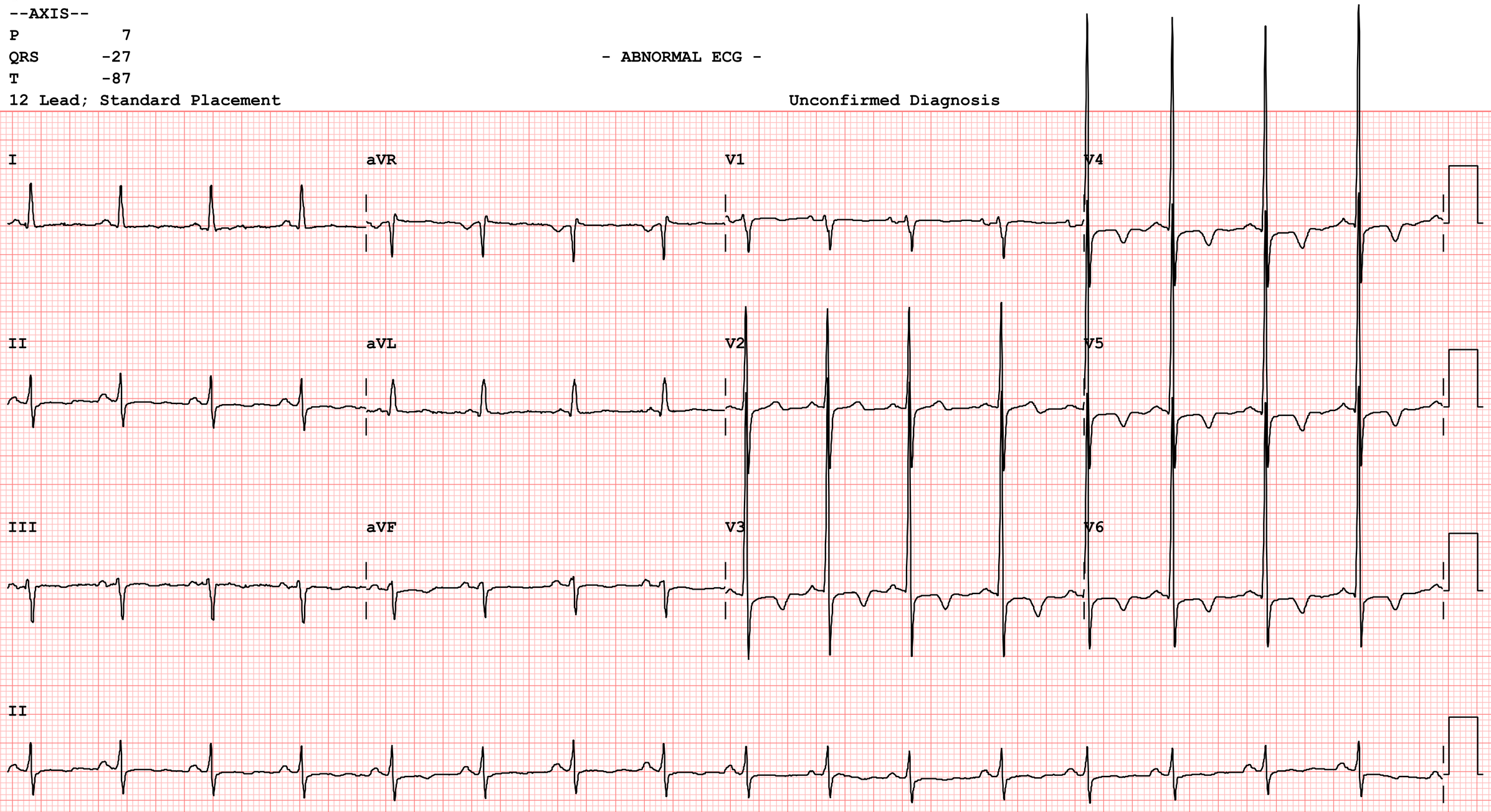
MARRI POCHAMMA 15/04/2021 14:11:01

60 Years Female SRINIVASA HEART CENTRE,HNK,WGL.

Rate	98	. SINUS RHYTHM.....normal P axis, V-rate 50- 99
RR	612	. PROBABLE LEFT ATRIAL ENLARGEMENT.....P >50mS, <-0.10mV V1
PR	127	. ABNORMAL R-WAVE PROGRESSION, EARLY TRANSITION.....QRS area>0 in V2
QRSD	83	. LVH WITH SECONDARY REPOLARIZATION ABNORMALITY.....multi-LVH criteria, abnrm ST-T
QT	349	
QTcB	446	
QTcF	411	
--AXIS--		
P	7	
QRS	-27	
T	-87	

- ABNORMAL ECG -

12 Lead; Standard Placement Unconfirmed Diagnosis



Device: Speed: 25 mm/sec Limb: 10 mm/mV Chest: 10.0 mm/mV F 60~ 0.15-150 Hz 100B CL P?